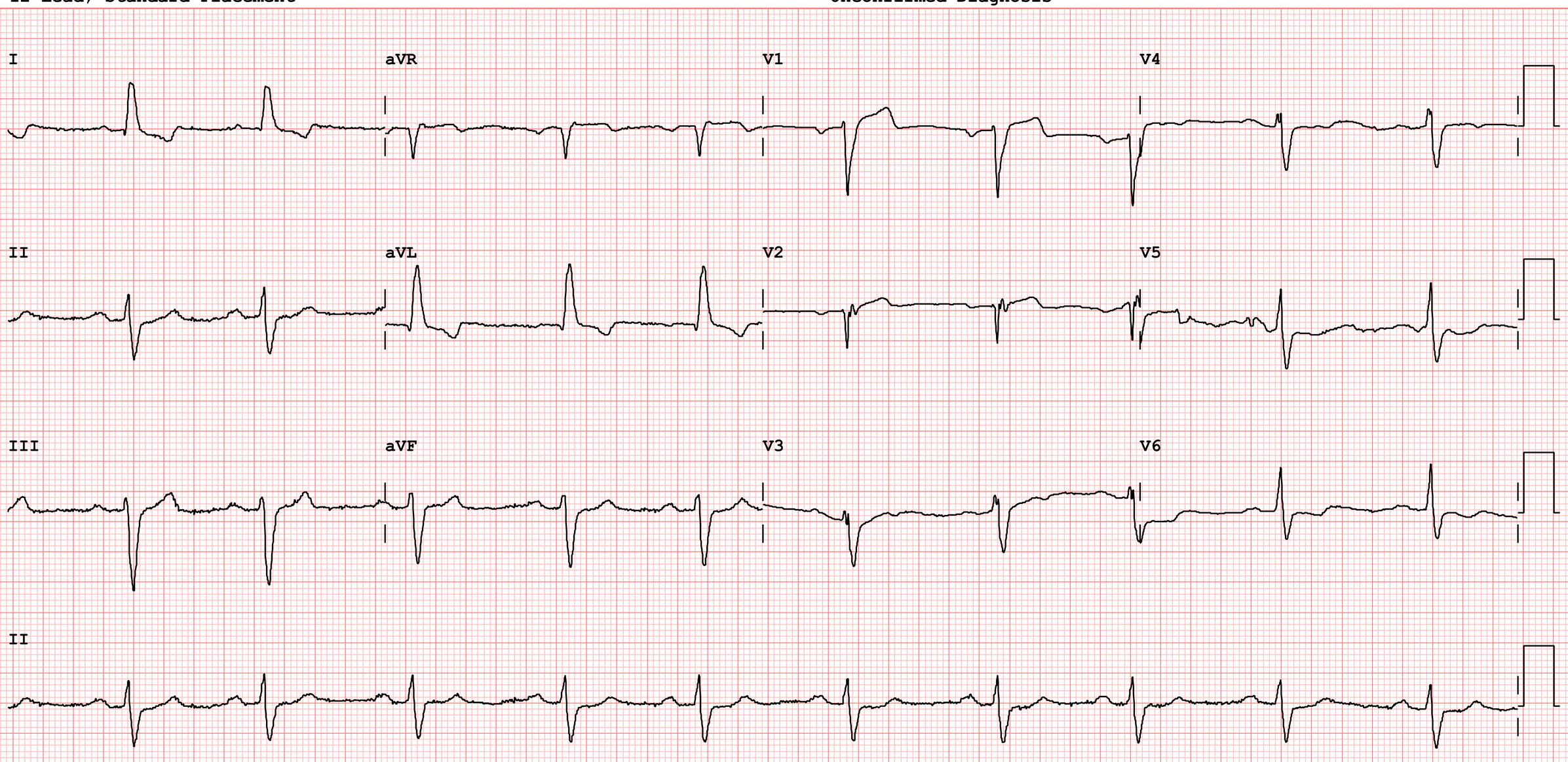
TS KUMAR 10/11/2022 10:36:15

74 Years Male SRINIVASA HEART CENTRE,HNK,WGL.

Rate	63	. SINUS RHYTHM.....normal P axis, V-rate 50- 99
RR	952	. BORDERLINE PROLONGED PR INTERVAL.....PR >212, V-rate 50- 90
PR	219	. PROBABLE LEFT ATRIAL ENLARGEMENT.....P >50mS, <-0.10mV V1
QRSD	128	. LEFT BUNDLE BRANCH BLOCK.....QRSd>120, broad/notched R
QT	386	. BASELINE WANDER IN LEAD(S) V1
QTcB	396	
QTcF	392	
--AXIS--		
P	67	
QRS	-49	
T	127	

- ABNORMAL ECG -

12 Lead; Standard Placement Unconfirmed Diagnosis



Device: Speed: 25 mm/sec Limb: 10 mm/mV Chest: 10.0 mm/mV F 60~ 0.15-150 Hz 100B CL P?